

Patient
Xatzopoulos Sakis Euthimis

Birth data: 09.10.1967

Date: 14.12.2017

Address:

Phone:

Specialist-Consultant: Human Light Sense

Organization: Human Light Sense

License:

Address: www.humanlightsense.com

Phone: 6934612760

E-mail: info@humanlightsense.com



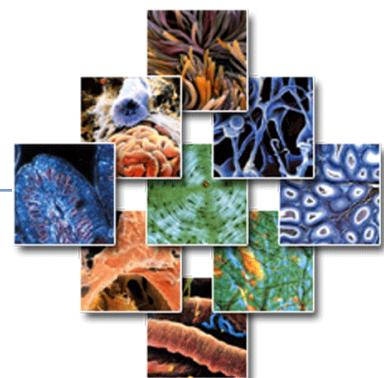

EXPRESS, interpretation of color.

100-81 Hyperfunctioning - strongly pronounced

80-61 Hyperfunctioning - marked

60-41 Hyperfunctioning - reasonably marked

40-0 Hyperfunctioning - feebly marked

Norm

0-30 Hypofunction - feebly marked

31-60 Hypofunction - reasonably marked

61-80 Hypofunction - marked

81-100 Hypofunction - strongly pronounced

All systems



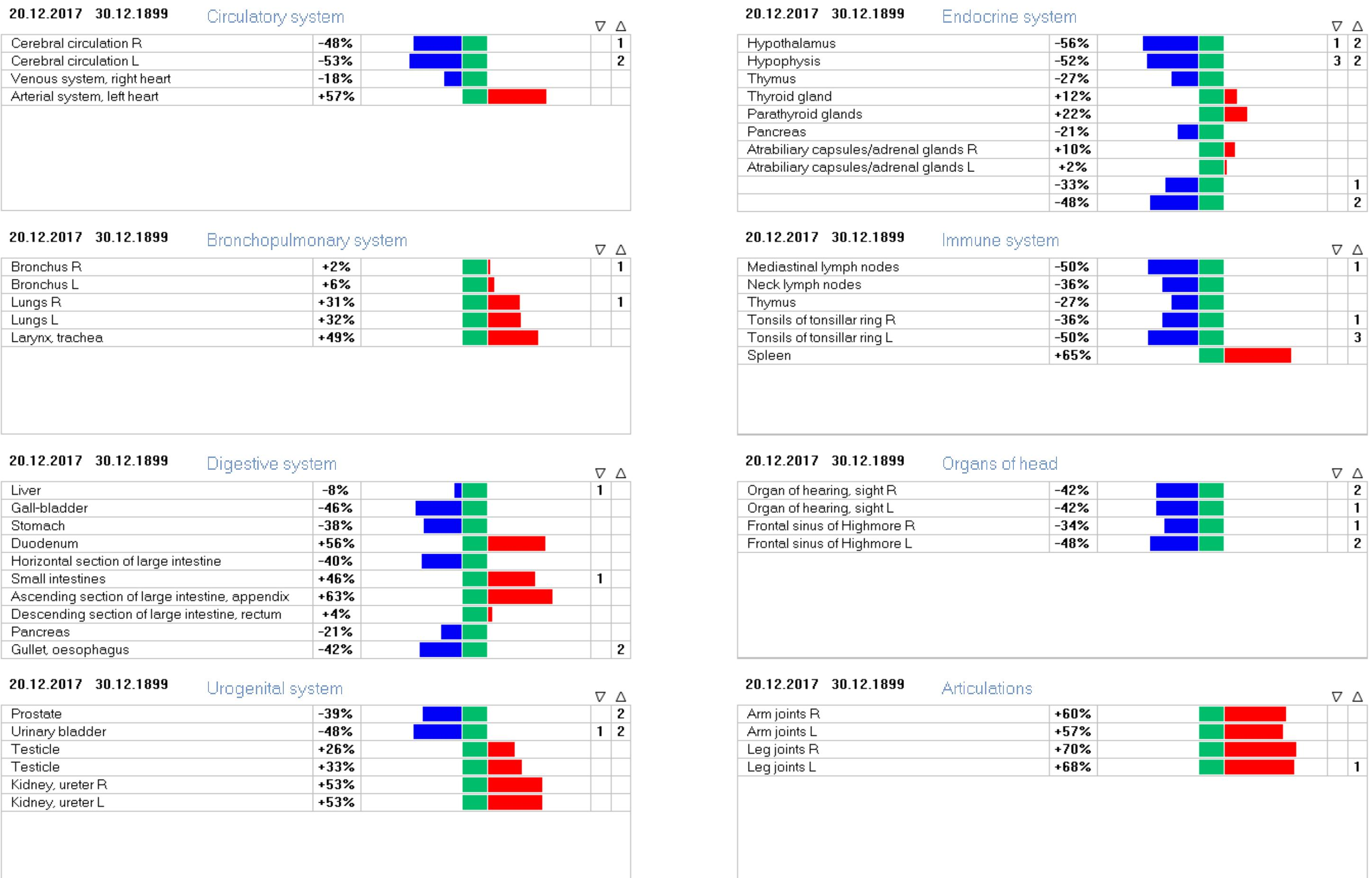

State of aura.



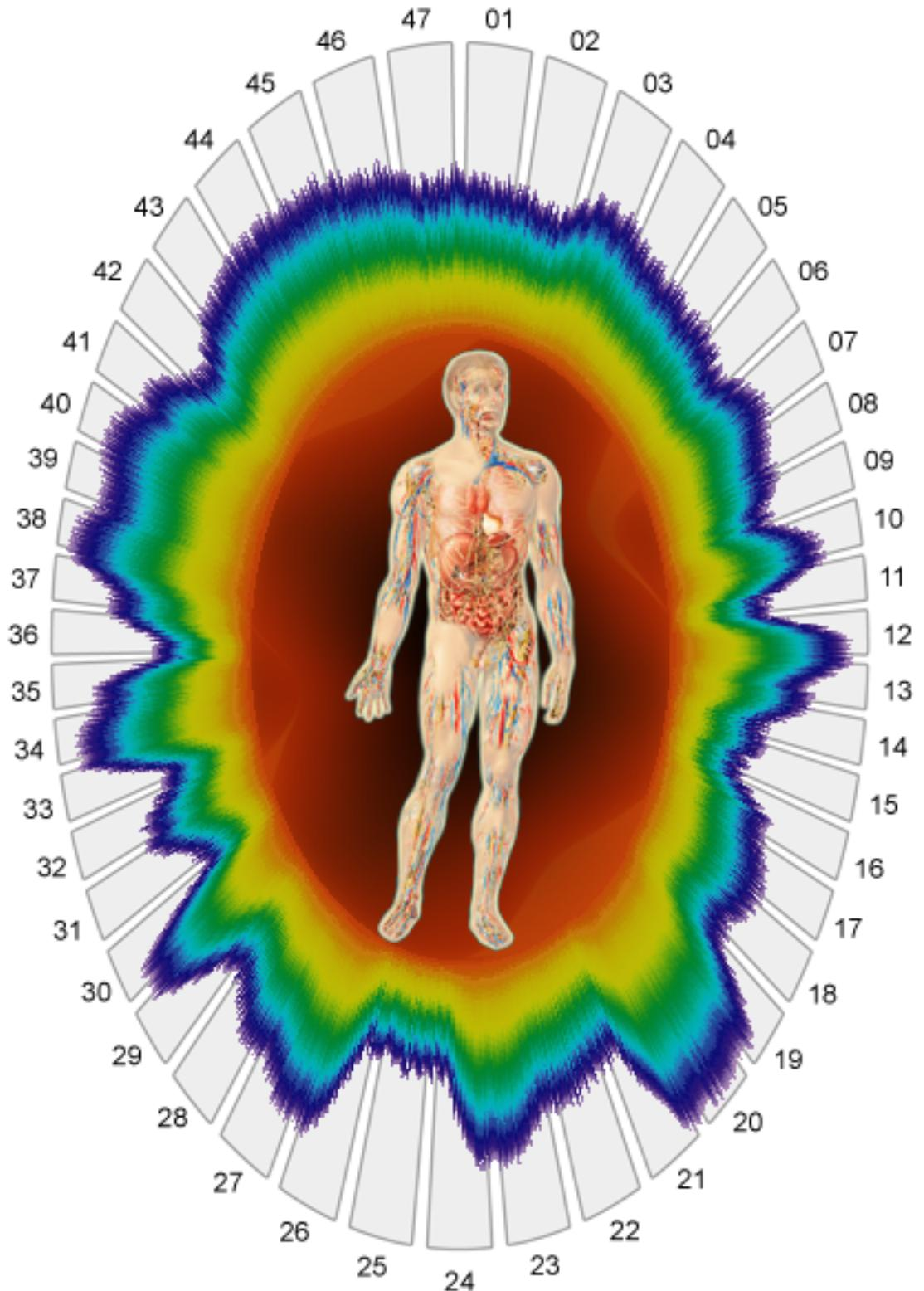

20.12.2017 6:46:28 μμ

- 01 ● -53 Left brain and its vessels.
- 02 ● -56 Cerebral trunk, little brain, left brain
- 03 ● -42 Organ of vision and hearing
- 04 ● -48 Paranasal mucosa and mucosa of left-side paranasal sinuses
- 05 ● -48
- 06 ● -50 Tonsils and limfoepitelialnoe left-side ring
- 07 ● -36 Lymph from the organs of the head and neck
- 08 ● -42 Esophagus
- 09 ● -50 Thoracic lymphatic duct
- 10 ● +22 Left-side thyroid gland
- 11 ● +57 Arterial circulation, left heart
- 12 ● +6 Left-side bronchus
- 13 ● +32 Left-side lung
- 14 ● +57 Joints of hands and shoulder girdle
- 15 ● +65 Spleen
- 16 ● -46 Gallbladder and biliary ways
- 17 ● -38 Stomach
- 18 ● +46 Small intestine
- 19 ● +4 Descending colon, rectum
- 20 ● +2 Left-side adrenal body
- 21 ● +53 Left-side kidney
- 22 ● -48 Urinary bladder
- 23 ● +33 Left-side testes
- 24 ● +68 Joints of the legs and left-side pelvic qirdle
- 25 ● +70 Joints of the legs and right-side pelvic girdle
- 26 ● +26 Right-side testes
- 27 ● -39 Prostate
- 28 ● +53 Right-side kidney
- 29 ● +10 Right-side adrenal body
- 30 ● +63 Ascending large intestine area
- 31 ● -40 Horizontal colon
- 32 ● +56 Duodenum
- 33 ● -8 Liver
- 34 ● -21 Pancreas
- 35 ● +60 Joints of hands and shoulder girdle
- 36 ● +31 Right-side lung
- 37 ● +2 Right-side bronchus
- 38 ● -18 Low tension circulation, right heart
- 39 ● +12 Right-side thyroid gland
- 40 ● -27 Thymus
- 41 ● +49 Larynx
- 42 ● -36 Tonsils and limfoepitelialnoe right-side ring
- 43 ● -33
- 44 ● -34 Paranasal mucosa and right-side paranasal sinuses
- 45 ● -42 Right-side organs of vision and hearing
- 46 ● -52 Cerebral trunk, cerebellum, right hemisphere
- 47 ● -48 Right hemisphere of the brain and its vessels